

**Flávio Ramalho Romero<sup>1\*</sup> and  
Rodolfo Brum Vieira<sup>2</sup>**

<sup>1</sup>PhD, Substitute professor of Neurosurgery at São Paulo State University, Botucatu – Brazil; Botucatu Brain and Spine Institute, Brazil

<sup>2</sup>MD, Neurosurgeon at Botucatu Brain and Spine Institute, Brazil

Received: 31 July, 2019

Accepted: 16 August, 2019

Published: 19 August, 2019

\*Corresponding author: Flavio Ramalho Romero, Department of Neurology and Psychiatry, UNESP, Botucatu, Rubião Junior District no number, Rubião Júnior, Botucatu (SP), Zip code: 18618-970, Brazil, Tel: 3811-6015; E-mail: [fromero@ig.com.br](mailto:fromero@ig.com.br)

<https://www.peertechz.com>



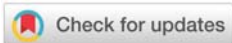

Clinical Image

**Intracranial aneurysm and  
subarachnoid hemorrhage in a  
4-years-old patient**

children with sudden headache and unexplained loss of consciousness. Treatment is challenging and technically demanding comparing with adult cases. Here we present a case of 4-years-old girl with sudden headache and seizures, with CT-scan showing subarachnoid hemorrhage and angio-CT with anterior communicating complex aneurysm. Our choice was microsurgical clipping and outcome was very good [1-5].

References

1. Yasin JT, Wallace AN, Madaelil TP, Osburn JW, Moran CJ, et al. (2019) Treatment of pediatric intracranial aneurysms: case series and meta-analysis. *J Neurointerv Surg* 11: 257-264. [Link: http://bit.ly/2MIR099](http://bit.ly/2MIR099)
2. Beez T, Steiger HS, Hanggi D (2016) Evolution of management of intracranial aneurysms in children: a systematic review of the modern literature. *J Child Neurol* 31: 773-783. [Link: http://bit.ly/2Y0IJBc](http://bit.ly/2Y0IJBc)
3. Slator N, Talibi SS, Mundil N, Thomas A, Lamin S, et al. (2019) Paediatric intracranial aneurysms: a British institutional review. *Childs Nerv Syst* 35: 1197-1205. [Link: http://bit.ly/31FnBdF](http://bit.ly/31FnBdF)
4. Kim M, Lee HS, Lee S, Park JC, Ahn S, et al. (2019) Pediatric Intracranial Aneurysms: Favorable Outcomes Despite Rareness and Complexity. *World Neurosurg* 125: 1203-1216. [Link: http://bit.ly/2Mjw2b1](http://bit.ly/2Mjw2b1)
5. Yasin JT, Wallace AN, Madaelil TP, Osburn J, Moran C, et al. (2019) Treatment of pediatric intracranial aneurysms: case series and meta-analysis. *Journal of NeuroInterventional Surgery* 11: 257-264. [Link: http://bit.ly/30cljIS](http://bit.ly/30cljIS)

Pediatric intracranial aneurysm (PIA) is a rare condition, accounting 7% of all intracranial aneurysms. A slight male predominance is observed (two to one) and 25% of lesions are in posterior circulation. PIA should be considered in

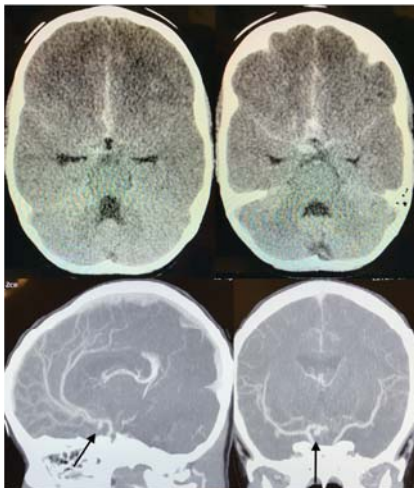

Figure 1: Upper images corresponding to CT-scan showing subarachnoid hemorrhage. Inferior images are from Angio-CT, and black arrows show a saccular aneurysm in Anterior Communicating Complex Artery.

Copyright: © 2019 Romero FR, et al. This is an open-access article distributed under the terms of the Creative Commons Attribution License, which permits unrestricted use, distribution, and reproduction in any medium, provided the original author and source are credited.